



Intranasal Tooth in a Patient with Cleft Lip and Palate



Rachid Boudi^{1*}, Fatima Zahra Benkarroum¹, Hakima Chhouli¹ and Bouabid El Mohtarim²

¹Department of Pediatric and Preventive Dentistry, Morocco

²Chief of Dental Department, Morocco

*Corresponding author: Rachid Boudi, Department of Pediatric and Preventive Dentistry, Morocco

Submission: 📅 November 11, 2017; Published: 📅 June 25, 2018

Abstract

The presence of an intranasal tooth is a rare clinical reported phenomenon mostly when it is associated with cleft lip and palate. It can cause several problems such as nasal obstruction, chronic rhinorrhea and phonetic problems. The treatment comprises the entire removal of this intranasal tooth. We report a case of a 2, 5 year old male child operated for bilateral cleft lip and palate who presented an intranasal tooth in the left nostril.

Keywords: Intranasal tooth; Rare case; Extraction

Introduction

Ectopic teeth can be founded in different places of the body such as: ovaries, testes, anterior mediastinum, and pre-sacral regions, maxillary sinus, mandibular condyle, coronoid process, chin, nose, and even orbit [1-3]. An increased prevalence of ectopic teeth is commonly related to patients suffering of cleft lip, alveolous and palate, cleidocranial dysplasia and Gardner syndrome. The presence of an intranasal tooth is a rare described clinical phenomenon [1,3]. It can cause several complications such as external body sensation, chronic rhinorrhea, nasal obstruction, phonetic problems...etc. [1,2]. We present a rare case of an intranasal tooth in a child with cleft lip and palate

Case Report

A 2, 5- year-old Moroccan child operated for bilateral cleft lip and palate (Figure 1 & 2) at 9 months of age. The child was examined in the department of pediatrics in the center of Consultations and Dental Treatment of Rabat. He presented with a complaint of having noticed a mass in left nostril which had caused nasal obstruction for several weeks. Medical history revealed that he was born with a bilateral cleft lip and palate. On examination, the child was found to have a deciduous dentition with the maxillary with both primary lateral incisors missing (Figure 2). A tooth was visible in the left nasal cavity (Figure 3 & 4). Radiographic examination showed an ectopic tooth in the left nasal cavity (Figure 5 & 6).

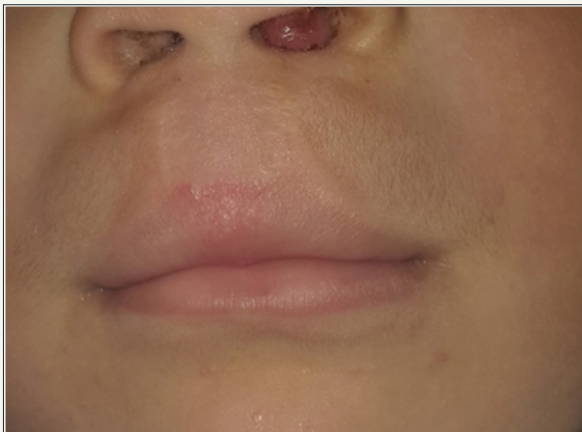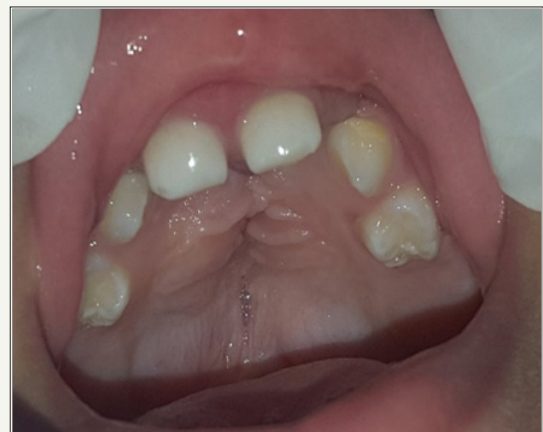

Figure 1 & 2: Photo of a child with operated cleft lip and palate and shows missing of maxillary lateral incisors.

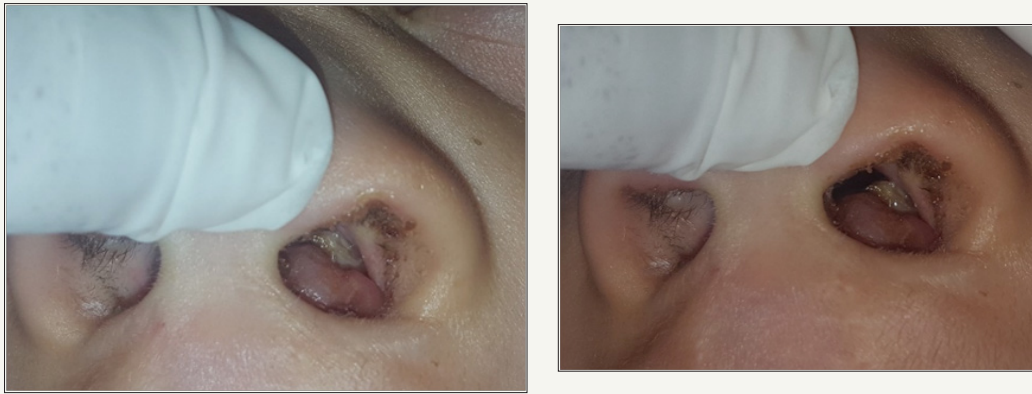

Figure 3 & 4: Nasally erupting tooth seen clinically.

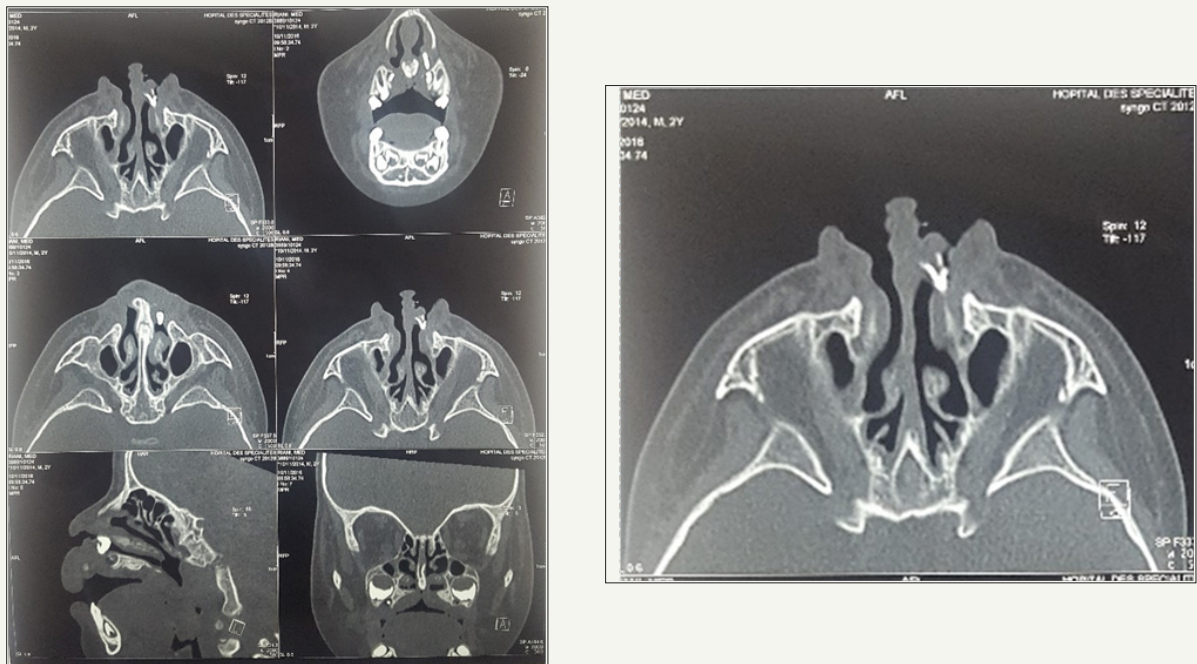

Figure 5 & 6: CT scans shows an ectopic tooth in the left nasal cavity.

Discussion

The prevalence of presence of supernumerary teeth is between 0.1 and 1%. The region of the upper incisors is the most affected location; in this case, it is known as mesideons [2]. The extra tooth has an atypical crown in vertical, horizontal or inverted position. It can arise on the palate as a supernumerary tooth, coronoid process, maxillary sinus, facial skin, and orbit or emerge into the nasal cavity [2-7]. Intranasal teeth are uncommon and they occur frequently in individuals with cleft lip and palate [4]. The first case of an intranasal tooth described was in 1797 by the German Poet Goethe [5]. The formation of an intranasal tooth may be related to genetic factors, osteomyelitis, the presence of cleft lip and palate, a consequence of trauma, or idiopathic [4]. But the exact etiology is not well defined [2]. Its incidence among the patients with cleft lip and palate is of 0.48 % [6]. Nasal teeth are associated with clinical signs like facial pain, epistaxis, rhinitis, nasal obstruction, foul smell, headache and naso-lacrimal duct obstruction. However, these symptoms are not always present in all the patients and sometimes intranasal tooth is asymptomatic [5,7]. Clinical investigation and radiographic

findings confirm the diagnosis of this ectopic tooth. So clinically, it appears as a hard white entity in the nostril, sometimes enveloped by granulation tissue and necrotic debris [7,8] (Figure 3 & 4).

Radiologic investigations, especially computed tomography (CT) scan, can easily expose precisely the ectopic tooth in the nose by identifying the pulpal structure and even to evaluate the depth of the eruption site [1,2,9]. Even panoramic radiographs can be helpful to provide whether the intranasal tooth is supernumerary, deciduous or permanent tooth but they are not always sufficient [7].

The differential diagnosis of intranasal teeth includes foreign bodies, anterior rhinoliths, bony sequestrum, calcified tumors, exostosis, fungal infection with intra nasal calcification, benign tumors including (osteoma, odontoma and enchondroma), malignant tumors (chondrosarcoma and osteosarcoma) [5,7,9].

The treatment consists in the extraction of the tooth. Even asymptomatic tooth should also be removed because of the possible reappearance of symptoms and eventual future

complications: abscesses, thrombosis of the cavernous sinus, dental deformities [6]. When this extractionnal approach is not possible, a close radiographic follow-up is recommended [3]. The surgical intervention is usually a minor ordinary operation but when the tooth has a bony socket in the floor of the nose, this procedure become extremely difficult to do. It can be intranasal or trans-nasal approach according to place this intranasal tooth [7]. Compared with a conventional approach, the treatment by endoscopic removal is advantageous for many reasons: optimal lighting, good identification of adjacent structures, precise dissection, reducing of the hospital stay and safety [3,8] many authors report that the best time to remove the ectopic nasal tooth is after the complete edification of the roots of permanent teeth to avoid inadvertent injury and recommend using a rigid endoscope for this operation [5,7].

Conclusion

Ectopic teeth can found in different sites of body. An intranasal tooth is a rare phenomenon. It could be a result of cleft lip and palate, traumatic injuries or idiopathic and may the origin of possible symptoms and eventual complications. Early diagnosis and extraction of intranasal teeth is important to avoid future complications. The endoscopic approach is safer and more efficient than a conventional approach.

References

1. Mohebbi S, Salehi O, Ebrahimpoor S (2013) Ectopic supernumerary tooth in nasal septum: A case study. *Iran J Otorhinolaryngol* 25(72): 183-186.
2. Choudhury B, Das AK (2008) Supernumerary tooth in the nasal cavity. *Med J Armed Forces India* 64(2): 173-174.
3. Thiagarajan S, Sambandan AP, Gopalakrishnan R (2016) Ectopic supernumery intranasal tooth. *Otolaryngology Online Journal*.
4. Dalben GS, Vargas VPS, Barbosa BA, Gomide MR, Consolaro A (2013) Intranasal tooth and associated rhinolith in a patient with cleft lip and palate. *Ear Nose Throat J* 92(3): E10-E14.
5. Akheel M, Chablani D (2015) Intranasal tooth: Incidental finding in two cases. *International Journal of Medical Imaging* 3(1-1): 1-4.
6. Oliveira HF, Vieira MB, Buhaten WMS, Neves CA, Seronni GP, et al. (2009) Tooth in nasal cavity of non-traumatic etiology: Uncommon affection. *Intl Arch Otorhinolaryngol* 13(2): 201-203.
7. Iwai T, Aoki N, Yamasbata Y, Omura S, Matsui Y, et al. (2012) Endoscopic removal of bilateral supernumerary intranasal teeth. *J Oral Maxillofac Surg* 70(5): 1030-1034.
8. Yeung KH, Lee KH (1996) Intranasal tooth in a patient with a cleft lip and alveolus. *Cleft Palate Craniofac J* 33(2): 157-159.
9. Kinoshita M, Nomura J, Yanase S, Tokuda T, Ohnishi Y, et al. (2007) Intranasal wisdom tooth. *Asian J Oral Maxillofac Surg* 19(2): 118-121.



Creative Commons Attribution 4.0 International License

For possible submissions Click Here

[Submit Article](#)



Orthopedic Research Online Journal

Benefits of Publishing with us

- High-level peer review and editorial services
- Freely accessible online immediately upon publication
- Authors retain the copyright to their work
- Licensing it under a Creative Commons license
- Visibility through different online platforms